頭部単純CTの正常像



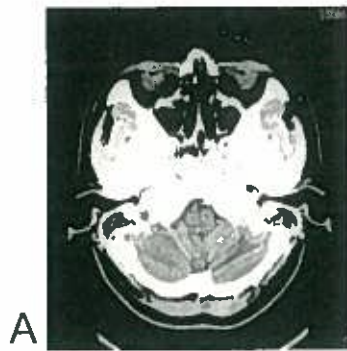

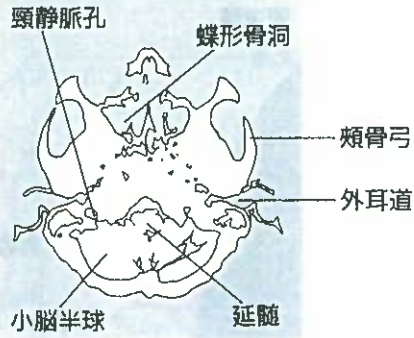

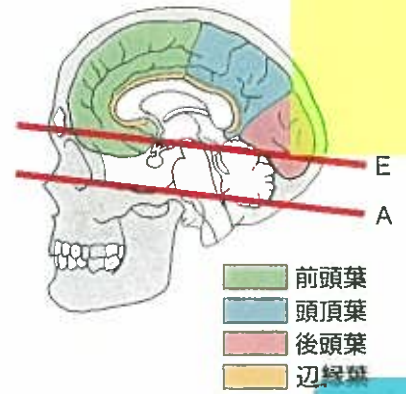

A~Eまでは5mm
ごとにスライスしている



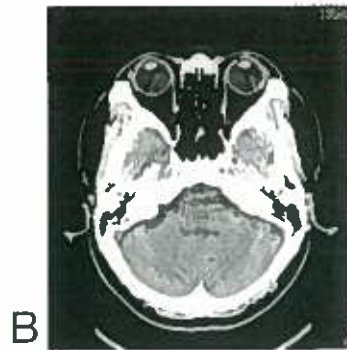

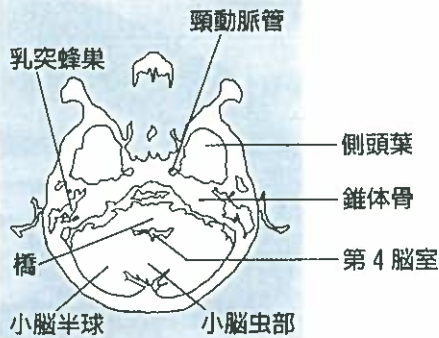

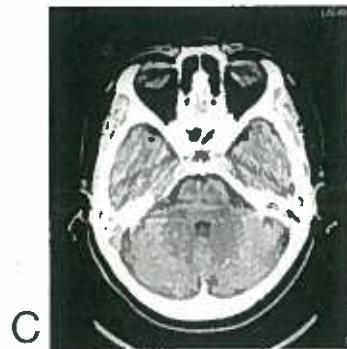

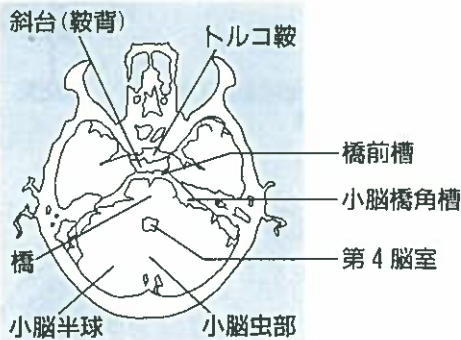

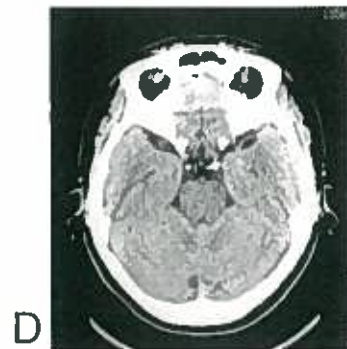

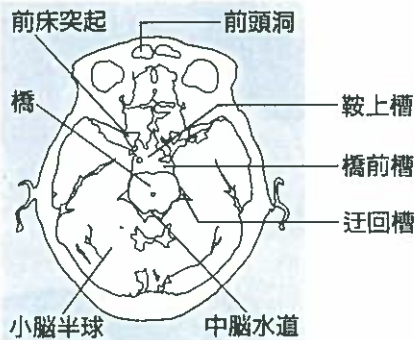

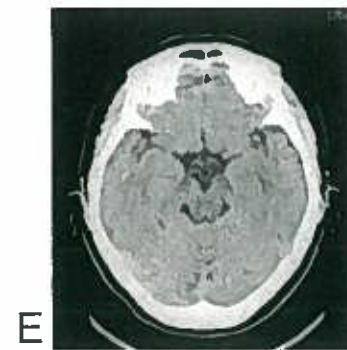

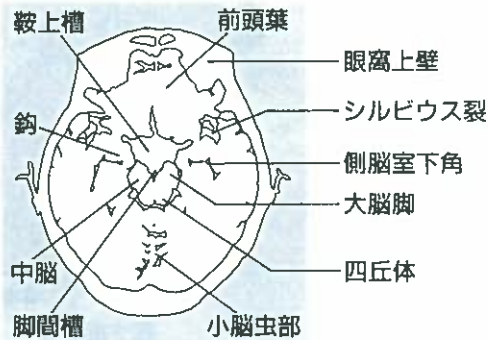

頭部造影CTの正常像



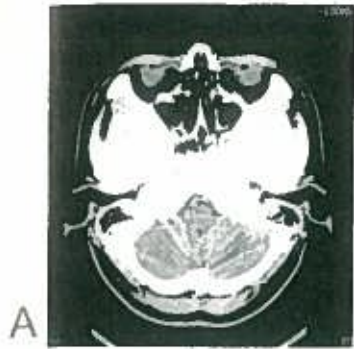

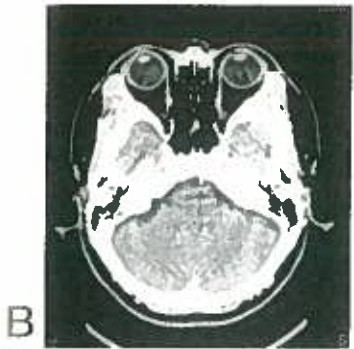

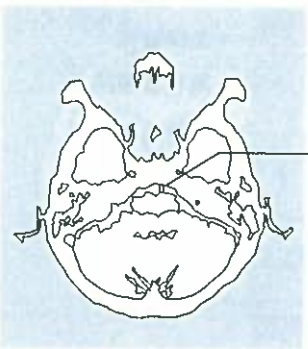

脳底動脈



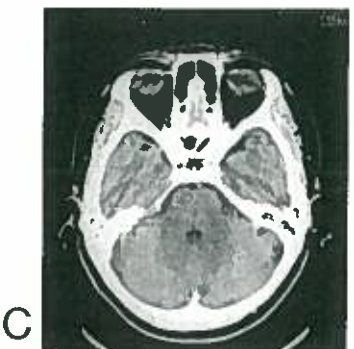

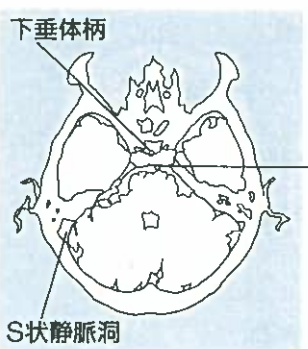

下垂体柄

脳底動脈

S状静脈洞



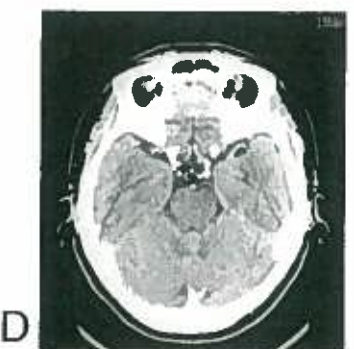

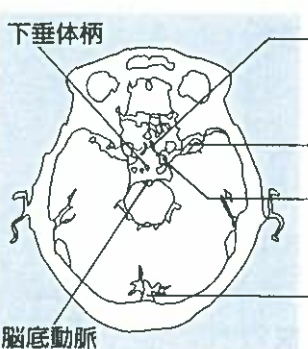

下垂体柄

前大脳動脈

中大脳動脈

内頸動脈

静脈洞交会

脳底動脈



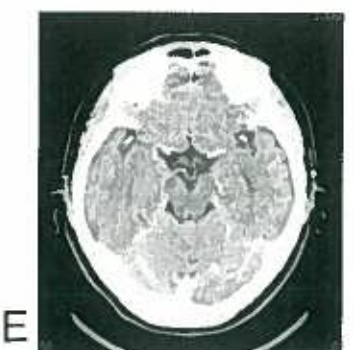

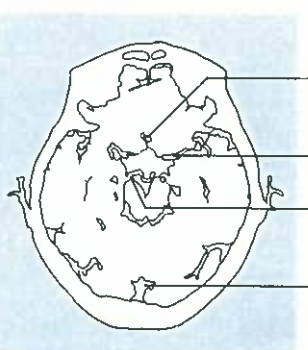

前大脳動脈

中大脳動脈

後大脳動脈

直静脈洞

頭部単純CTの正常像



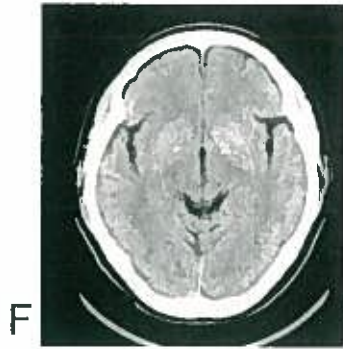

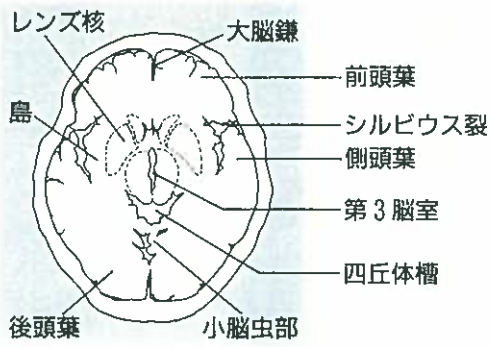

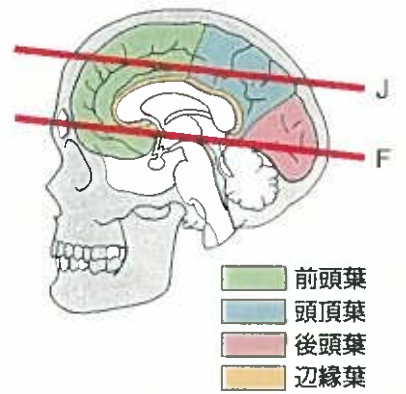

F～Jまでは10mmごとにスライスしている

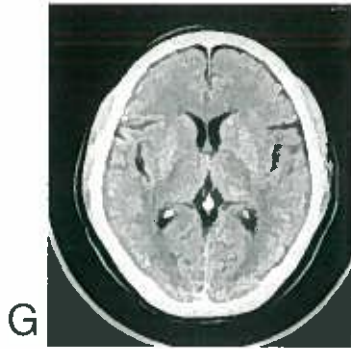

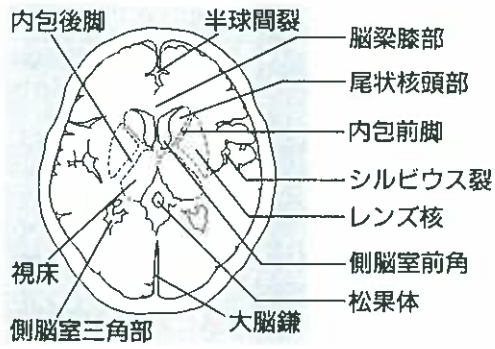

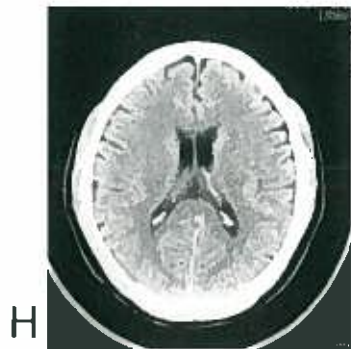

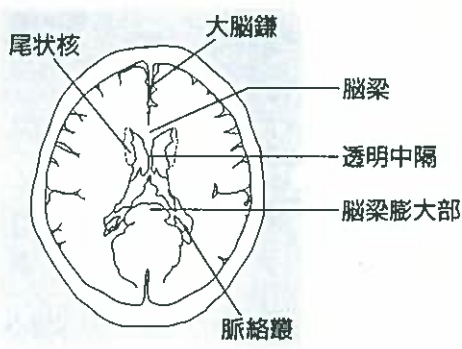

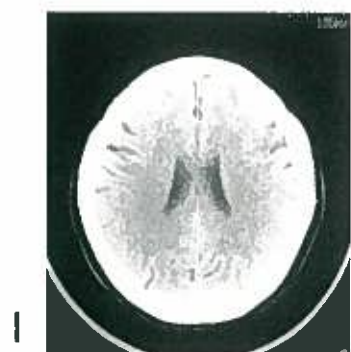

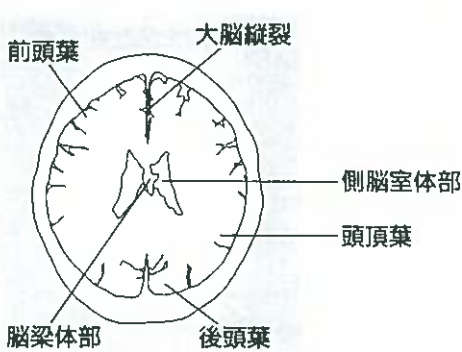

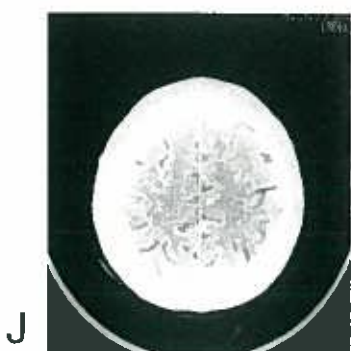

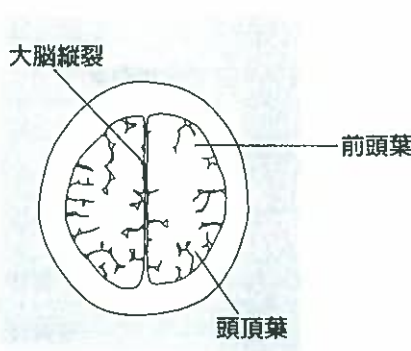

頭部造影CTの正常像

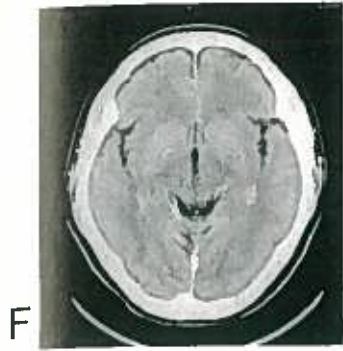

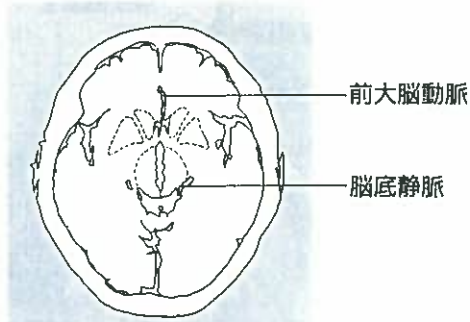

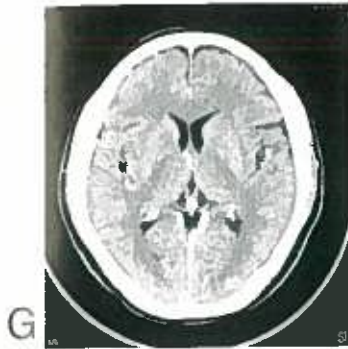

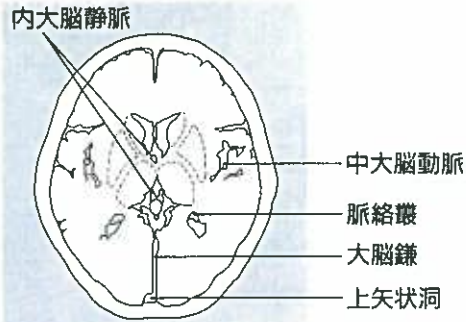

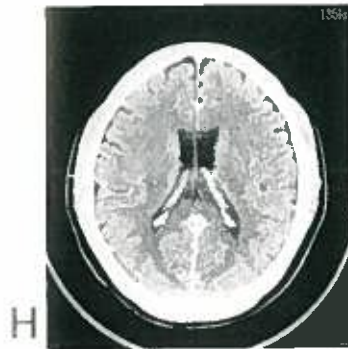

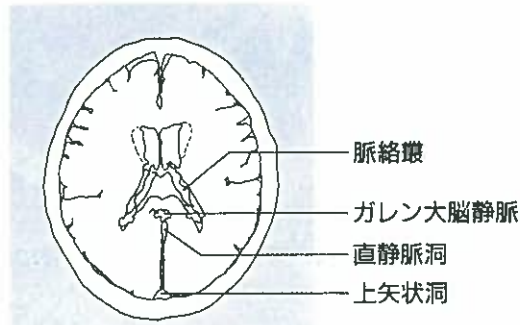

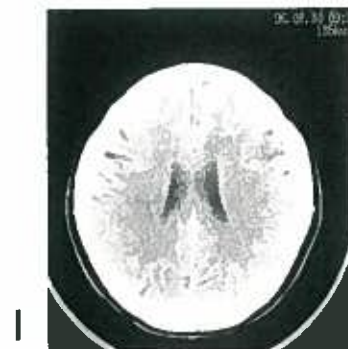

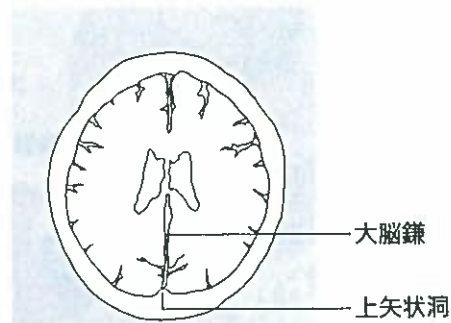

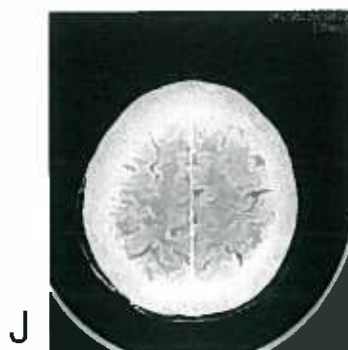

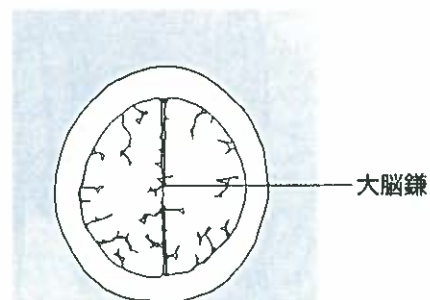

イラストでみる頭部の解剖

【カラー口絵指導】
前原忠行/宗近宏次



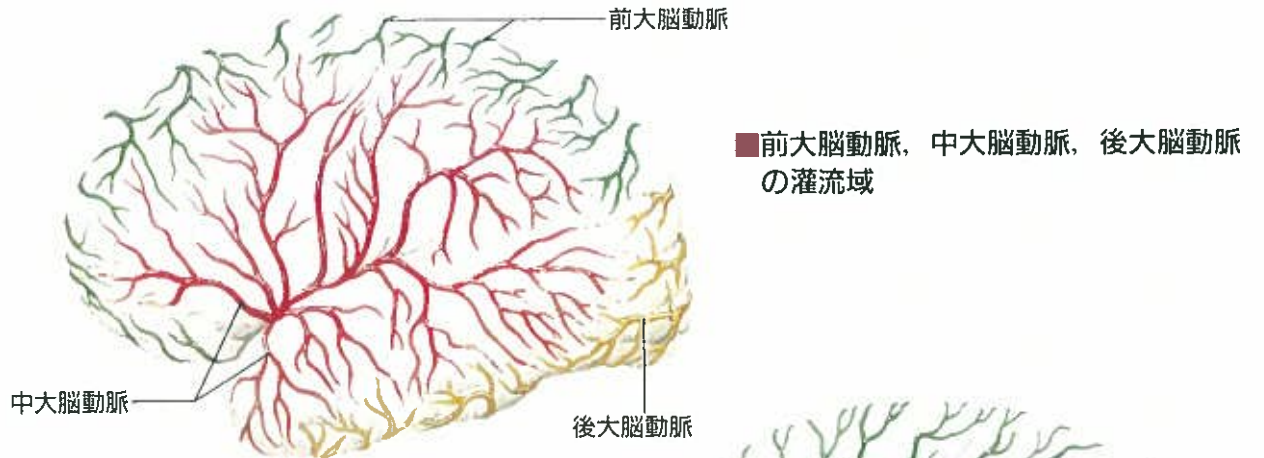

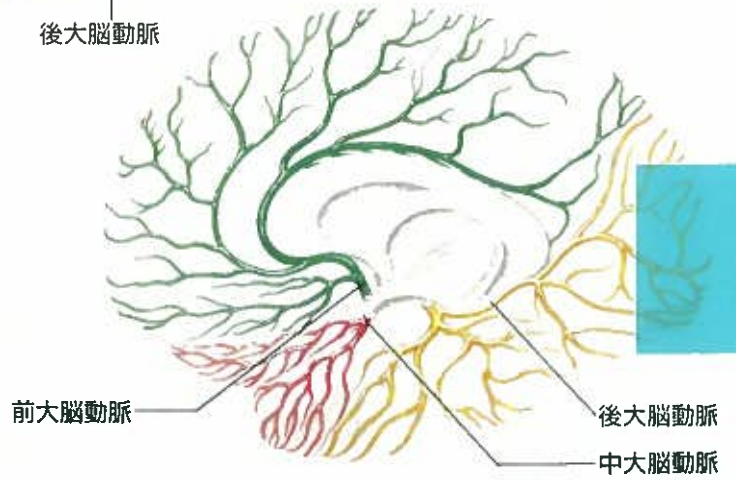

■血管支配領域



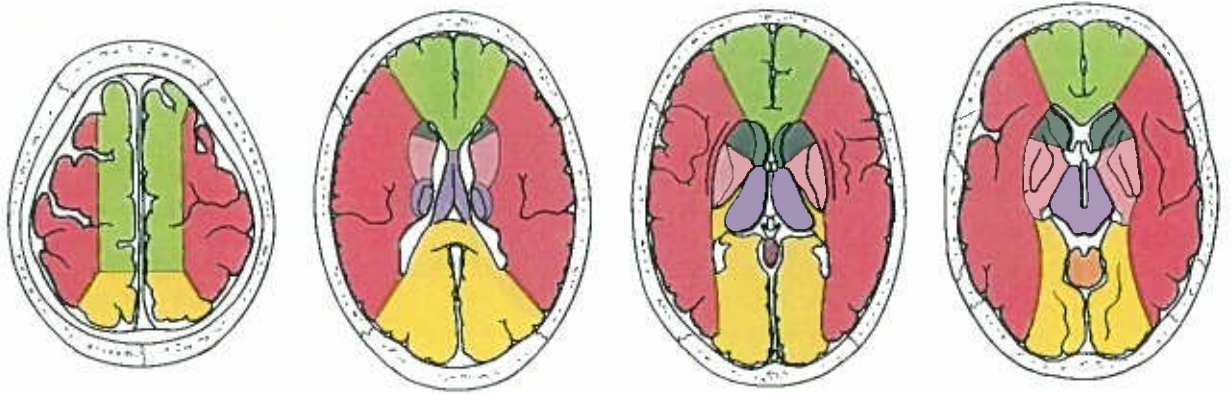

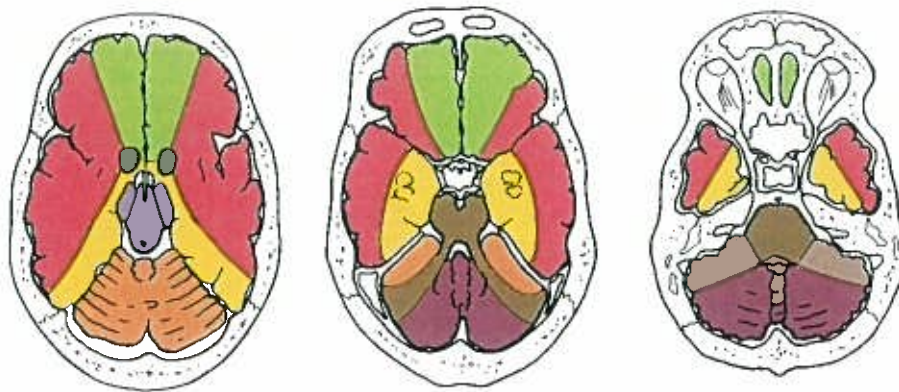

- 前大脳動脈
- 終末枝
- 中心枝
- 中大脳動脈
- 終末枝
- 中心枝
- 後大脳動脈
- 終末枝
- 中心枝
- 上小脳動脈
- 後下小脳動脈
- 前下小脳動脈
- 傍正中動脈・周回動脈



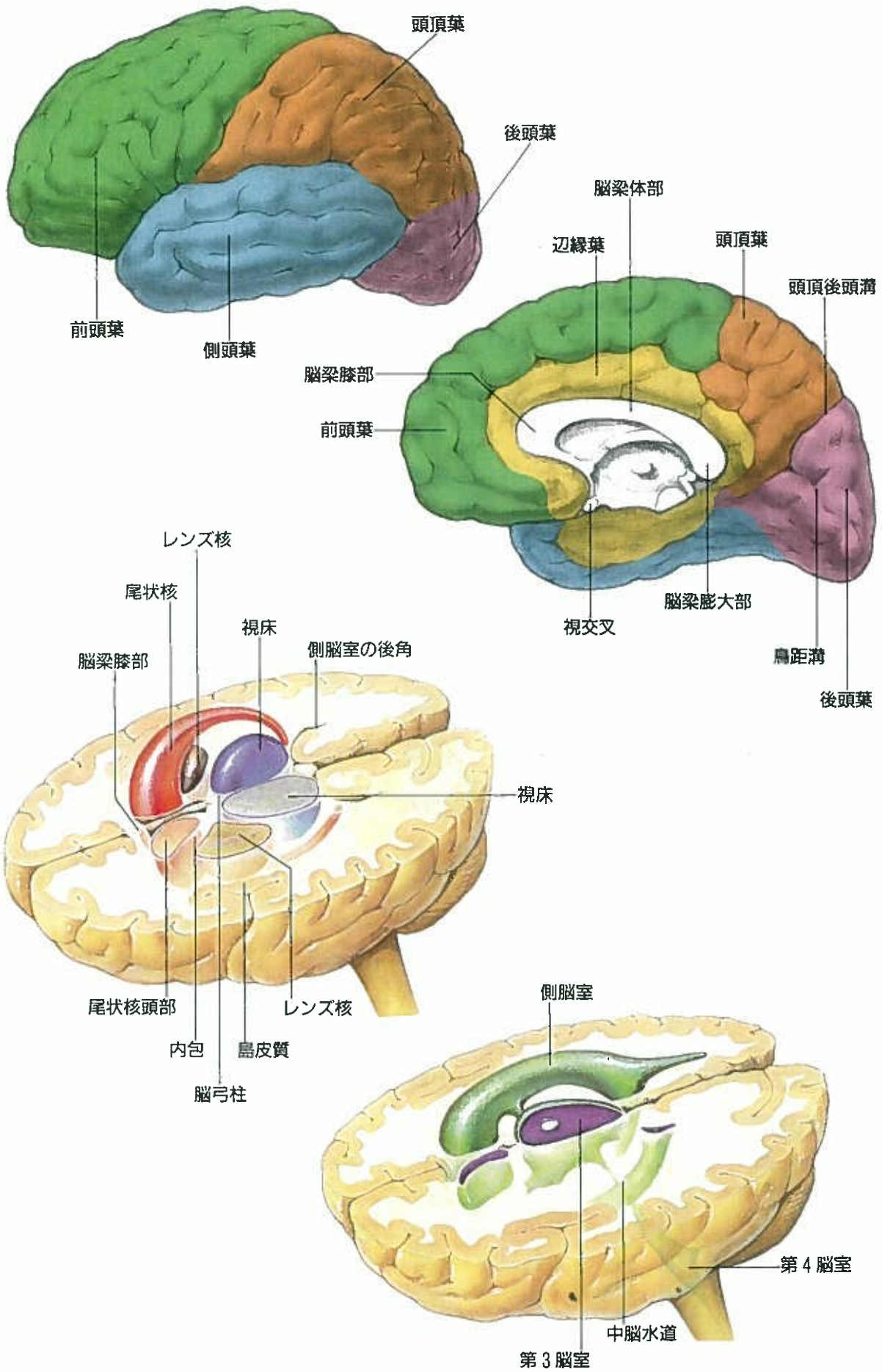

胸部造影CTの正常像【縦隔条件】



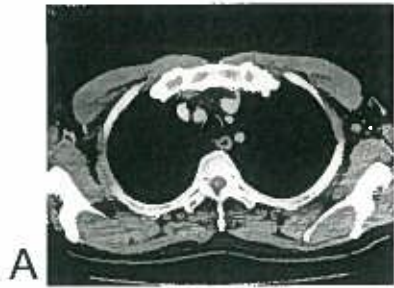

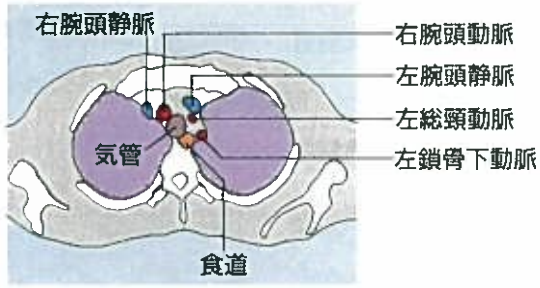

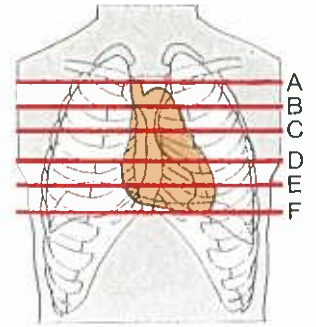

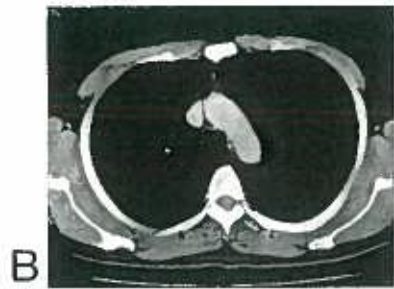

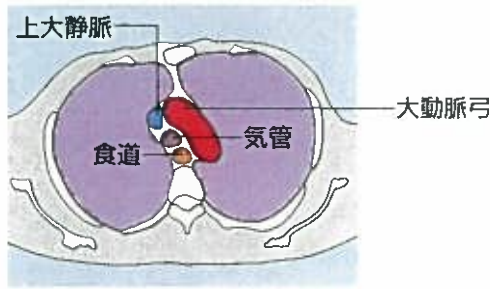

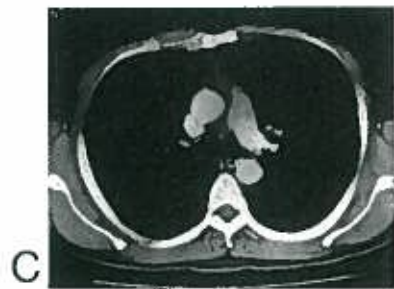

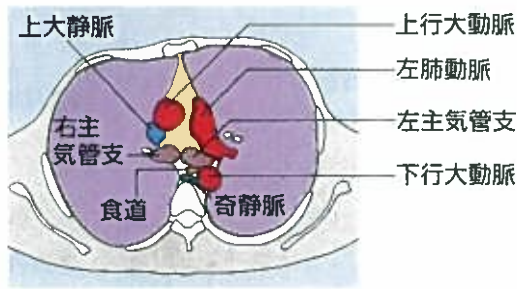

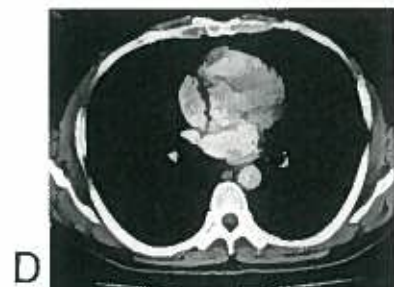

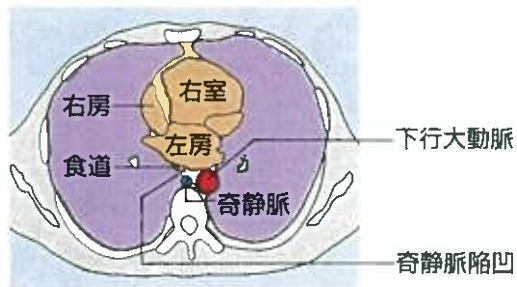

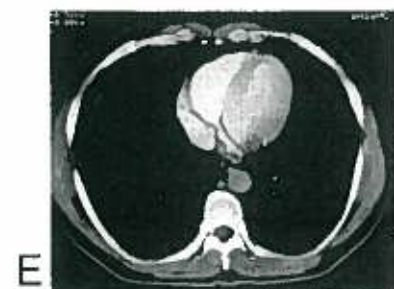

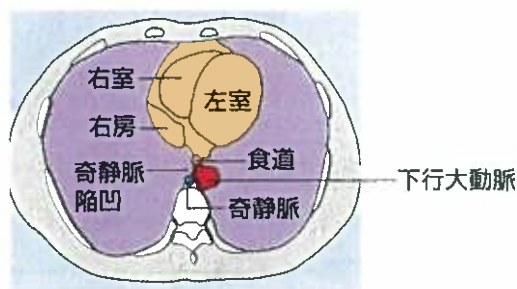

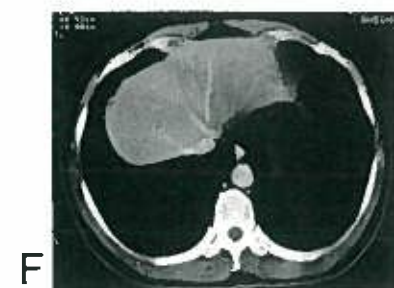

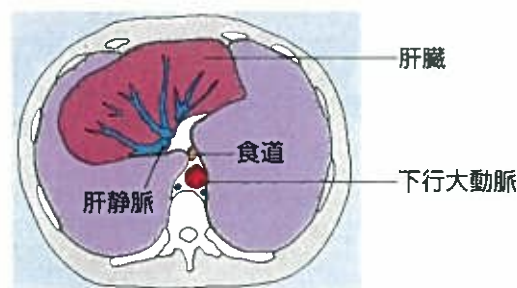

胸部造影CTの正常肺野像



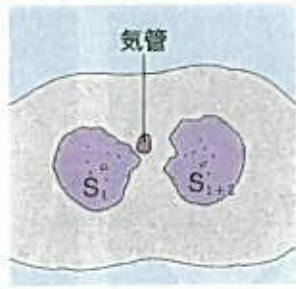

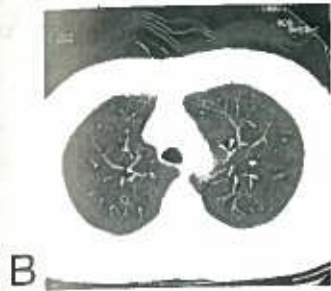

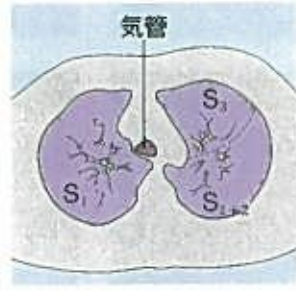

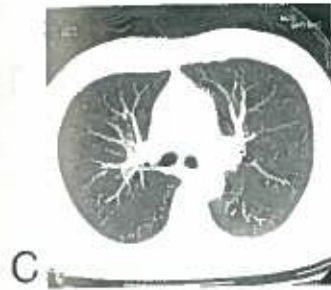

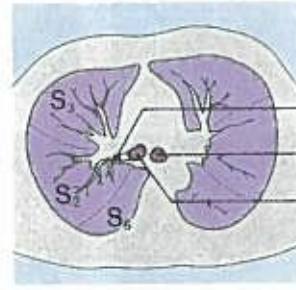

右上葉気管支
左主気管支
右主気管支



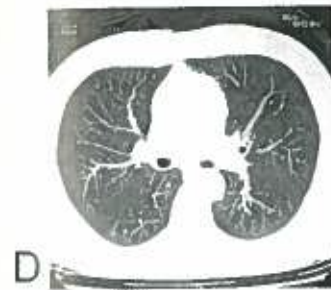

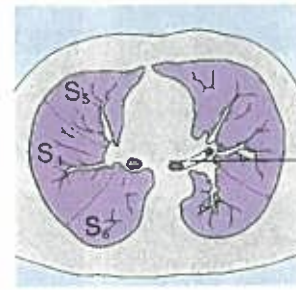

左上葉気管支

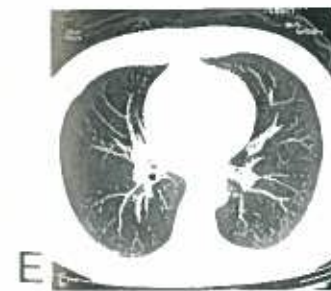

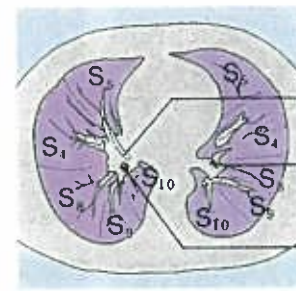

中葉気管支
左下葉気管支
中間気管支幹



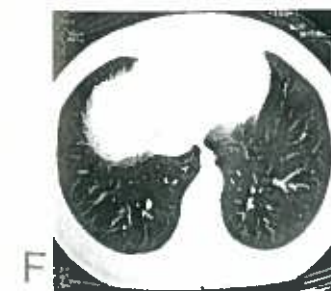

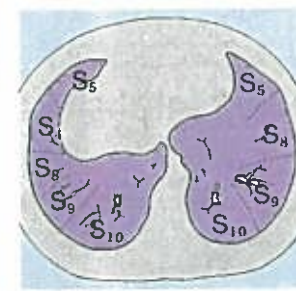

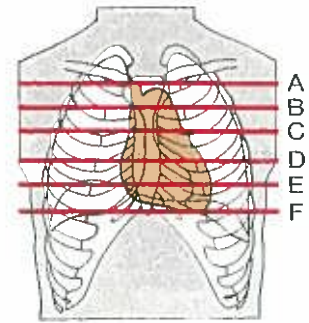

A
B
C
D
E
F

イラストでみる胸部の解剖

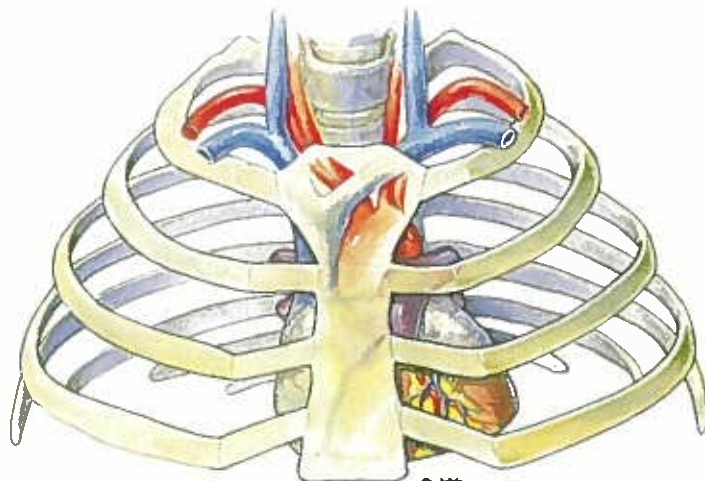

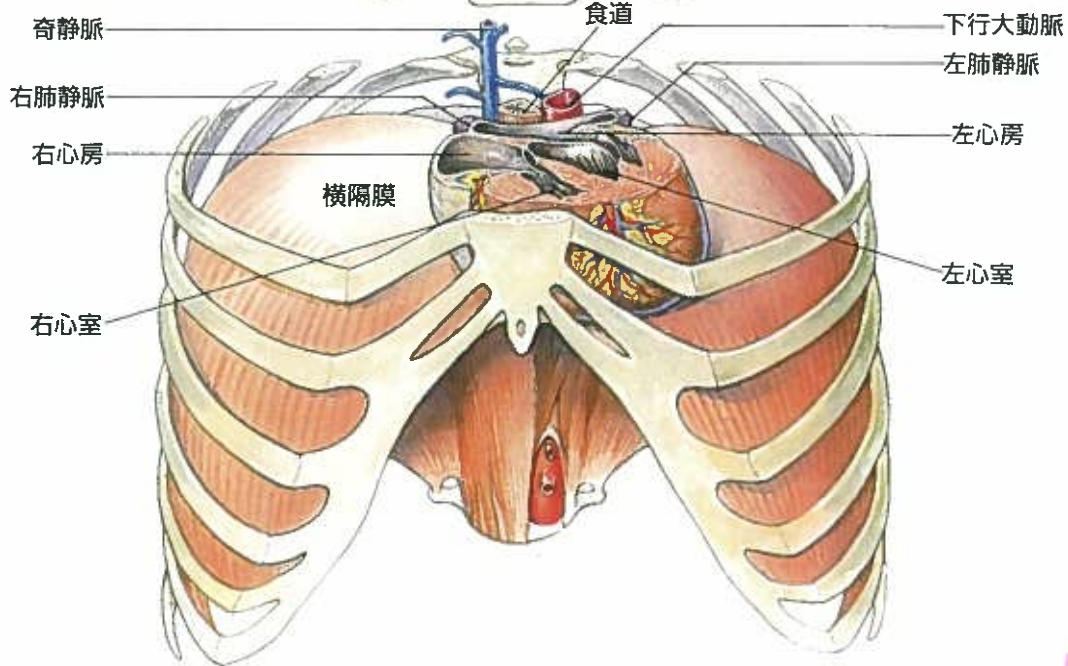

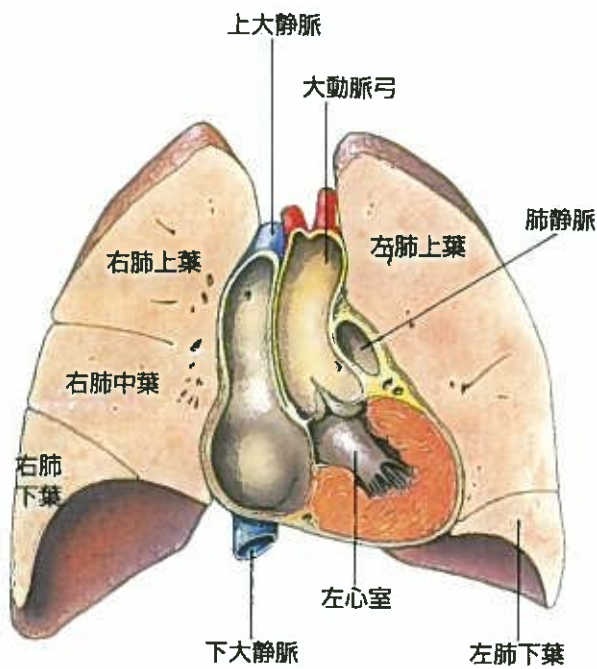

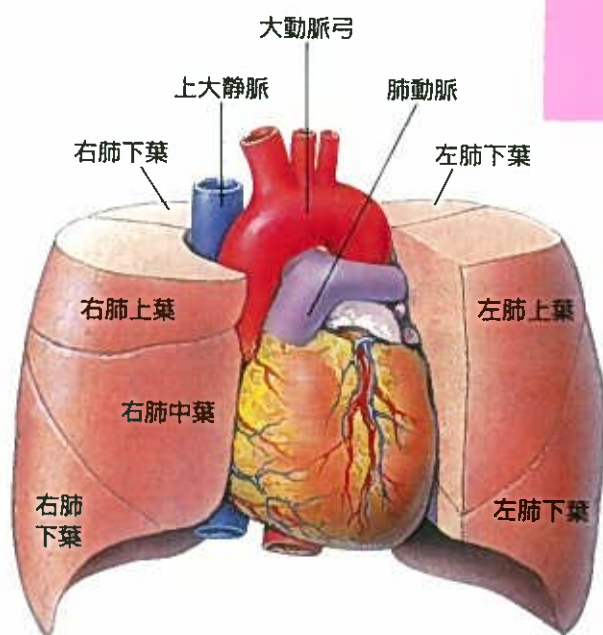

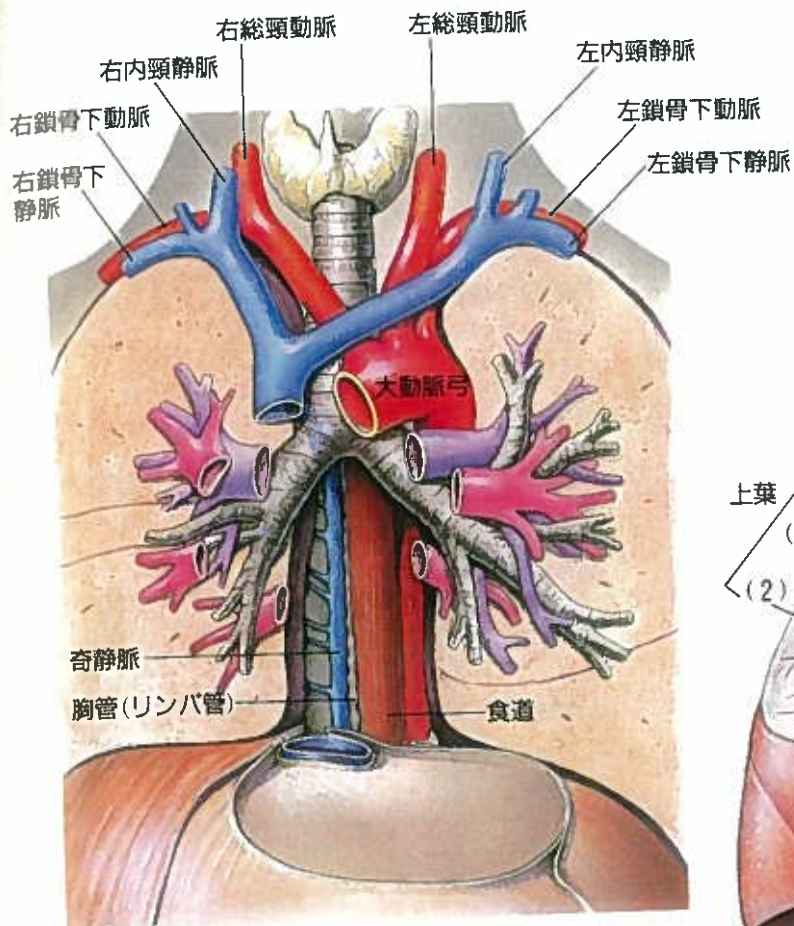

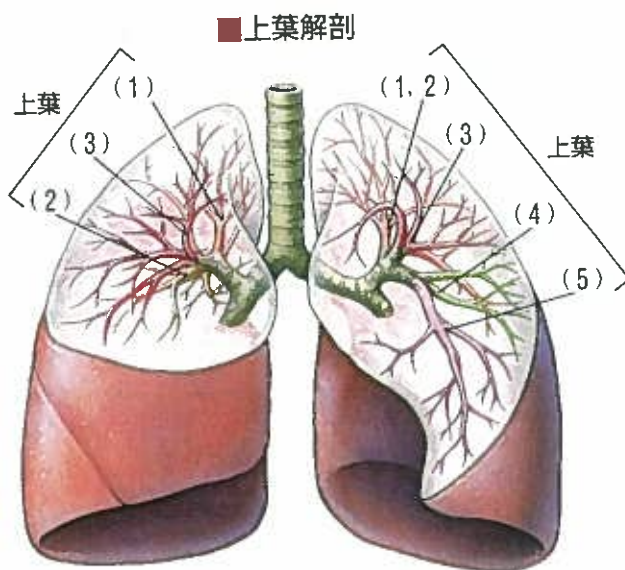

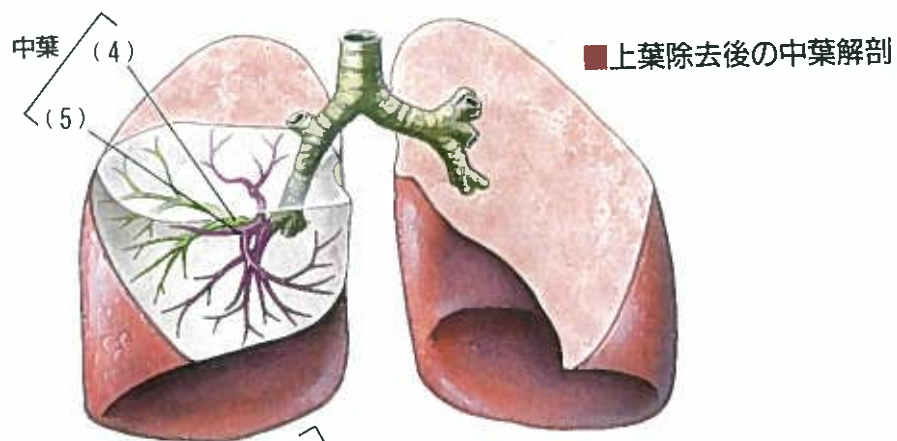

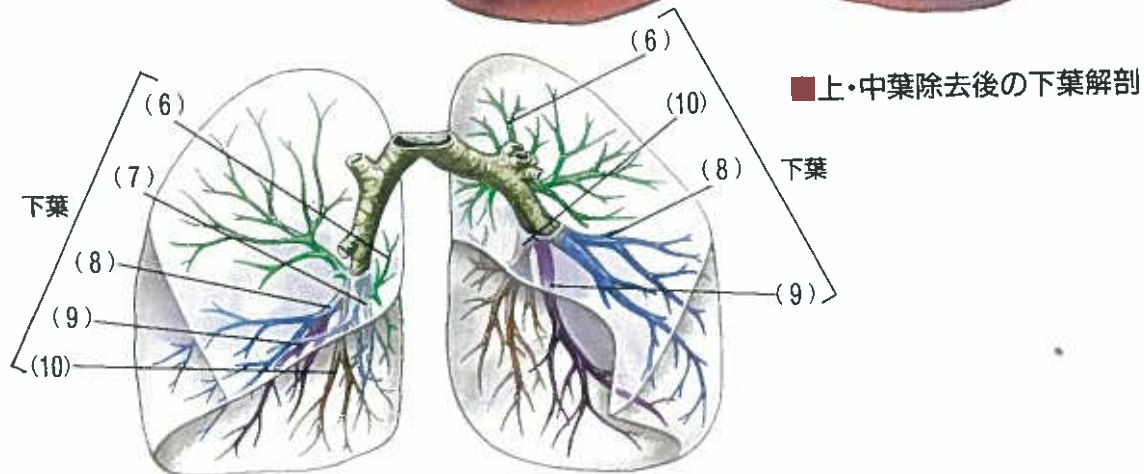

腹部単純CTの正常像



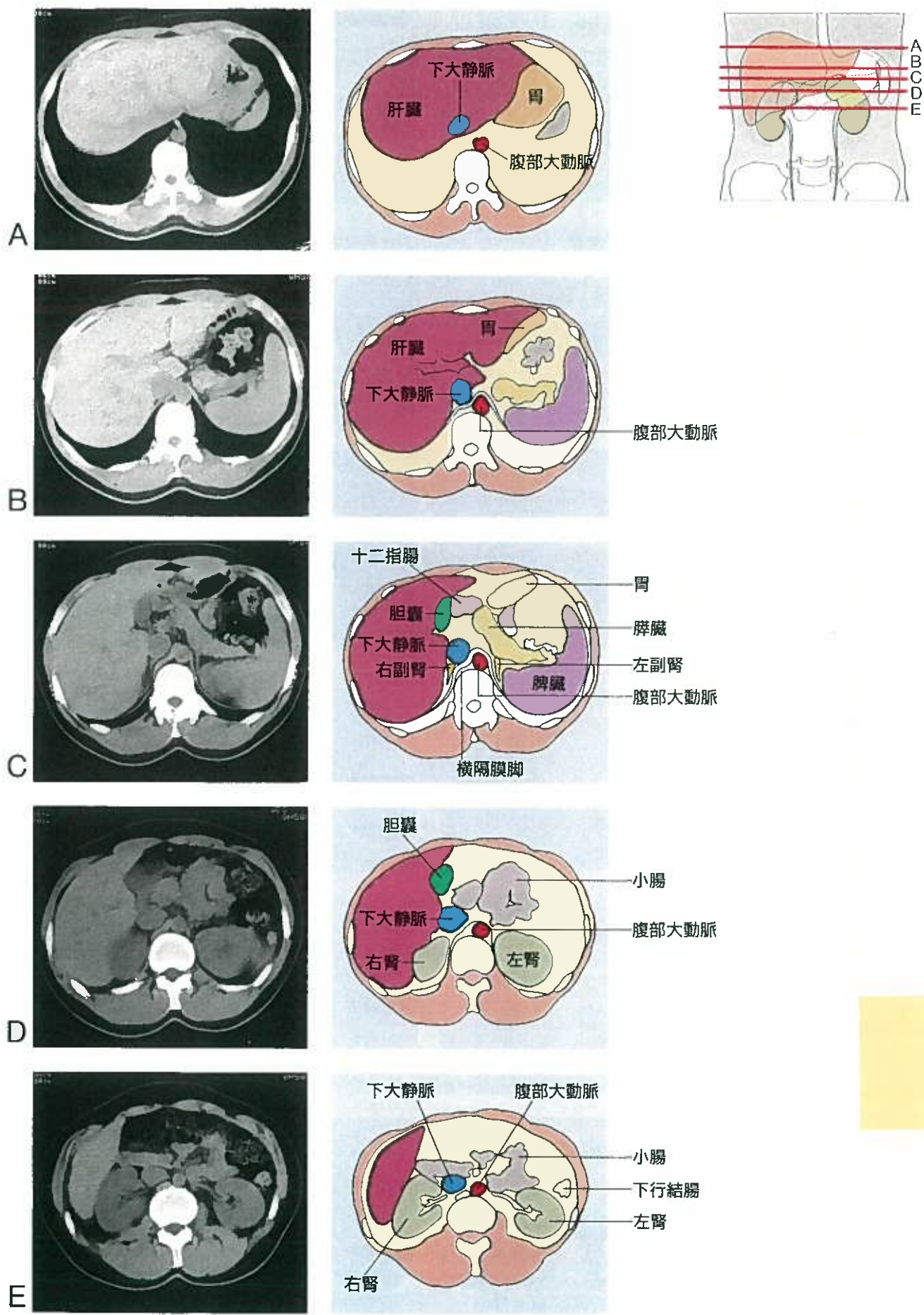

腹部造影CTの正常像



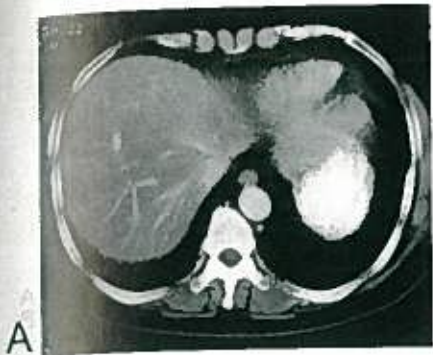

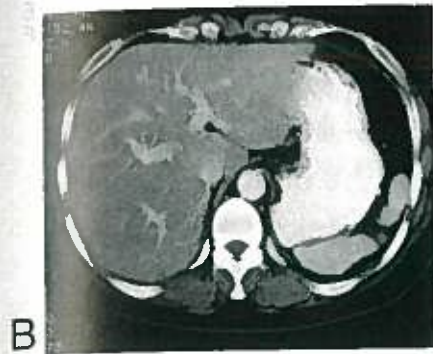

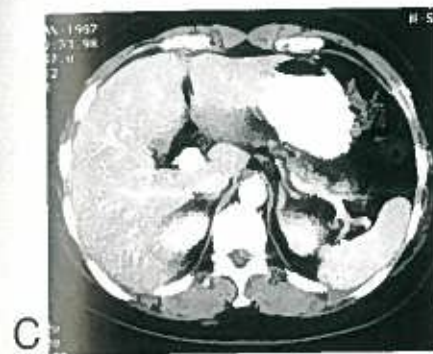

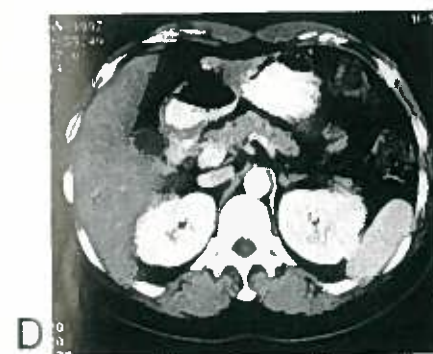

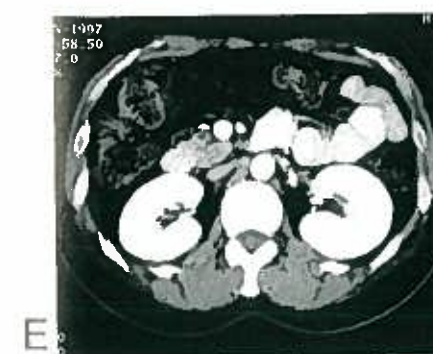

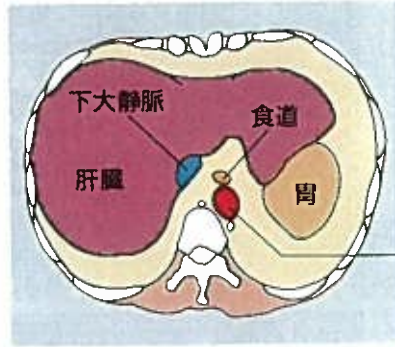

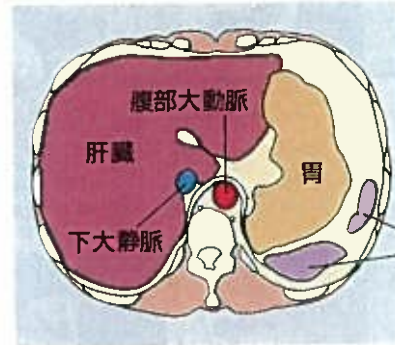

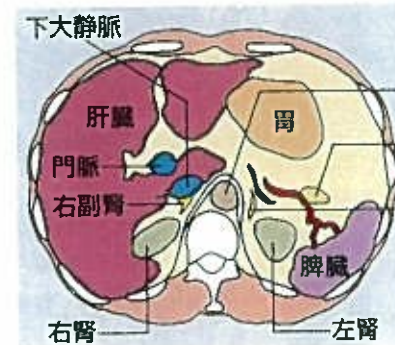

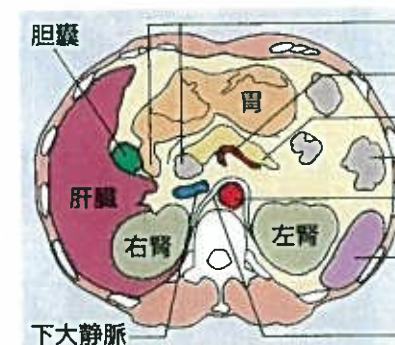

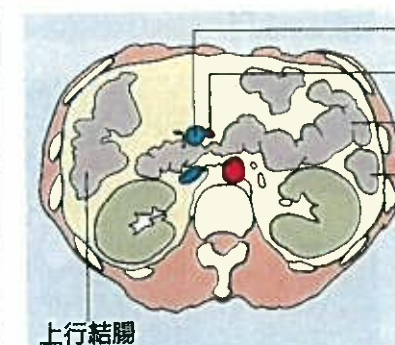

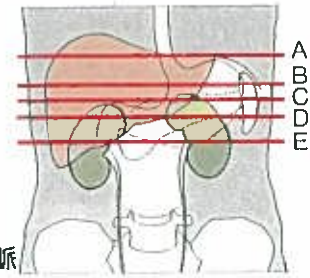

腹部大動脈

脾臓

腹部大動脈

膵尾部

左副腎

十二指腸

脾動脈

膵(体部)

下行結腸

腹部大動脈

脾臓

横膈膜脚

上腸間膜静脈

上腸間膜動脈

小腸

下行結腸

上行結腸

骨盤腔CTの正常像【女性】



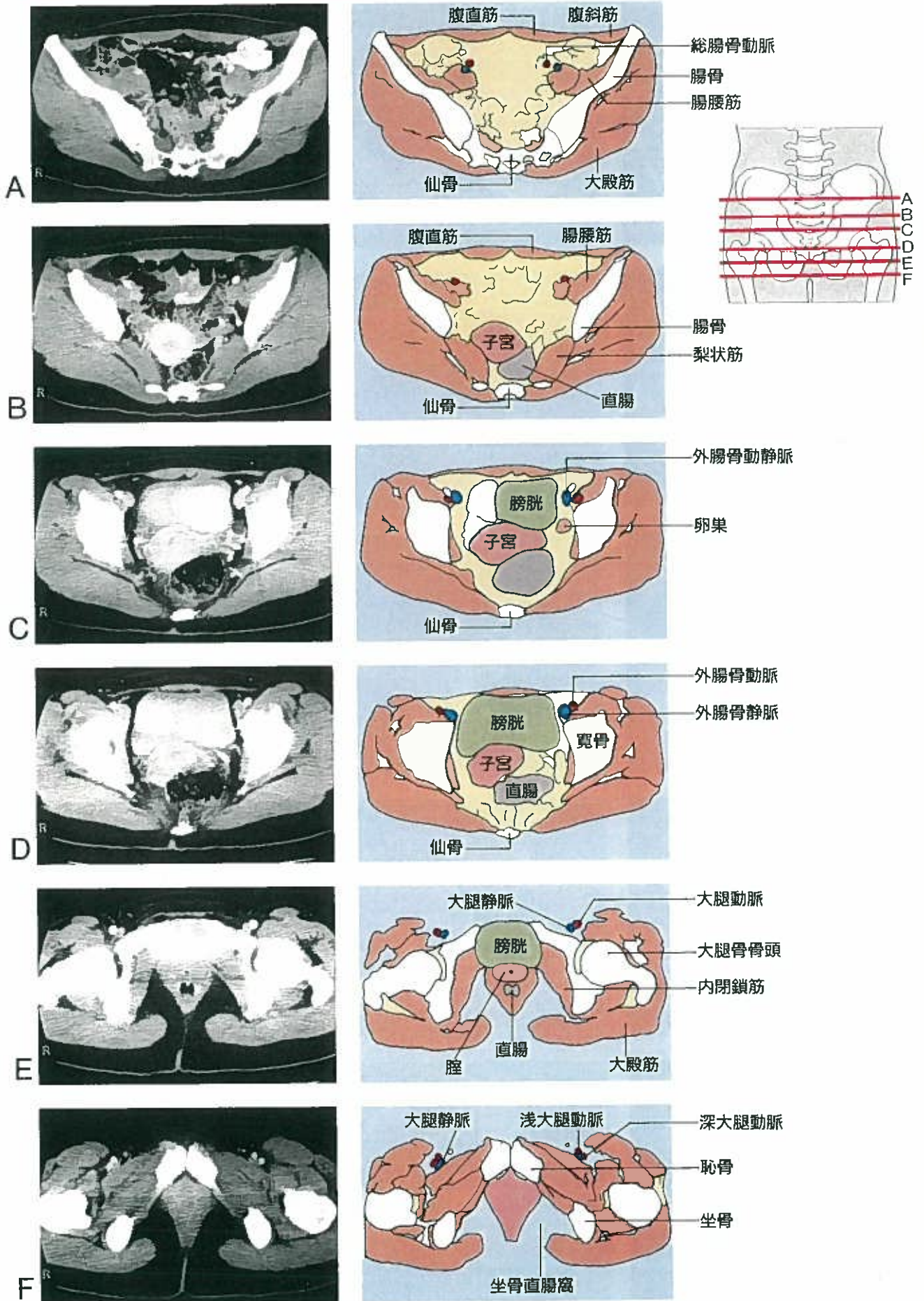

イラストでみる腹部の解剖



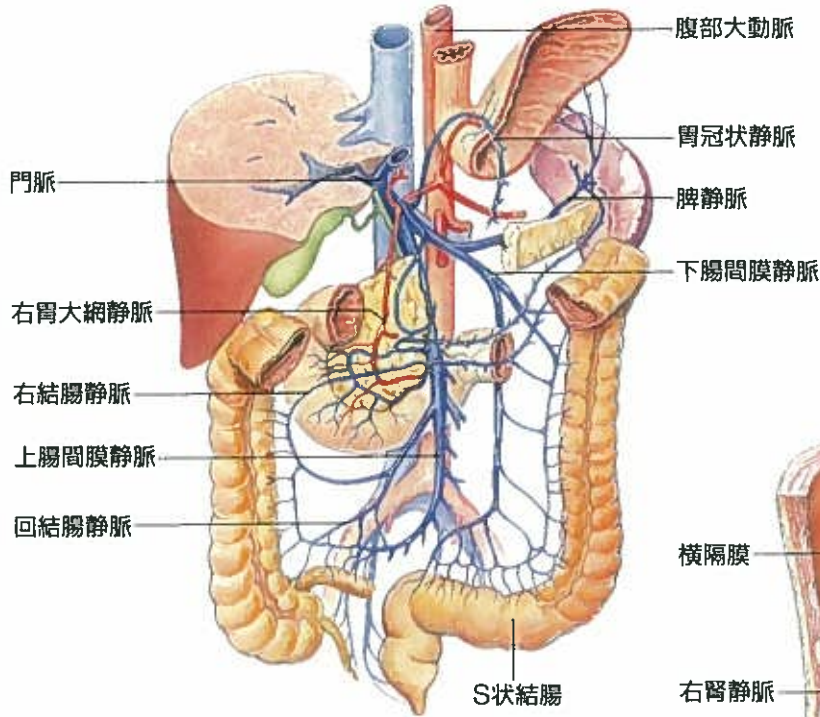

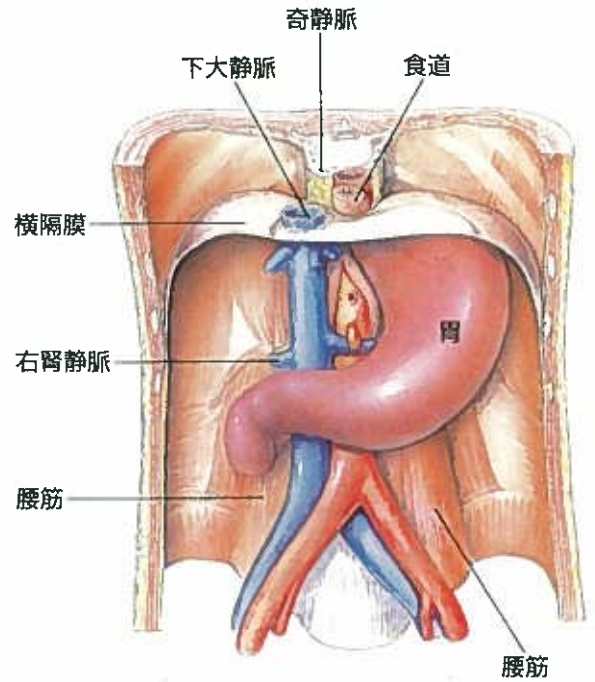

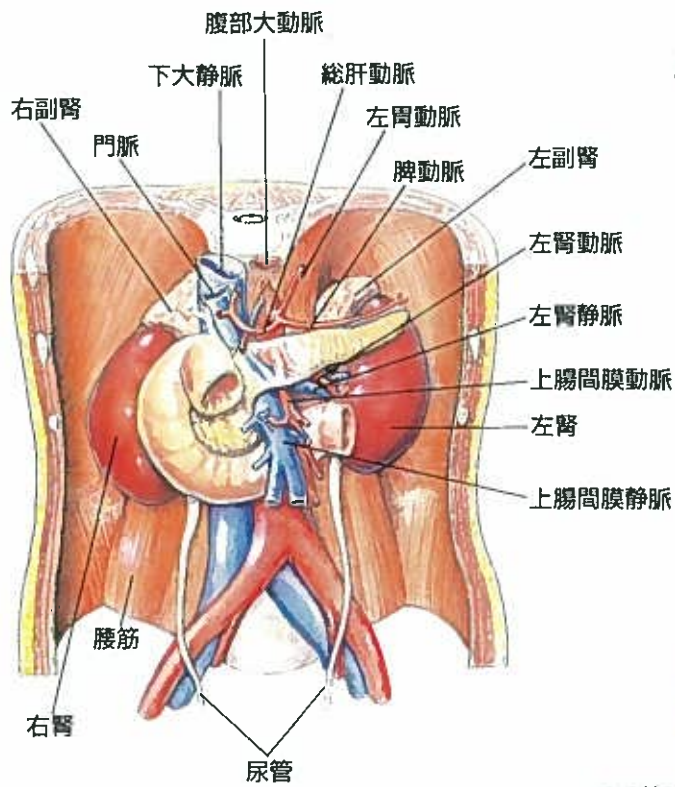

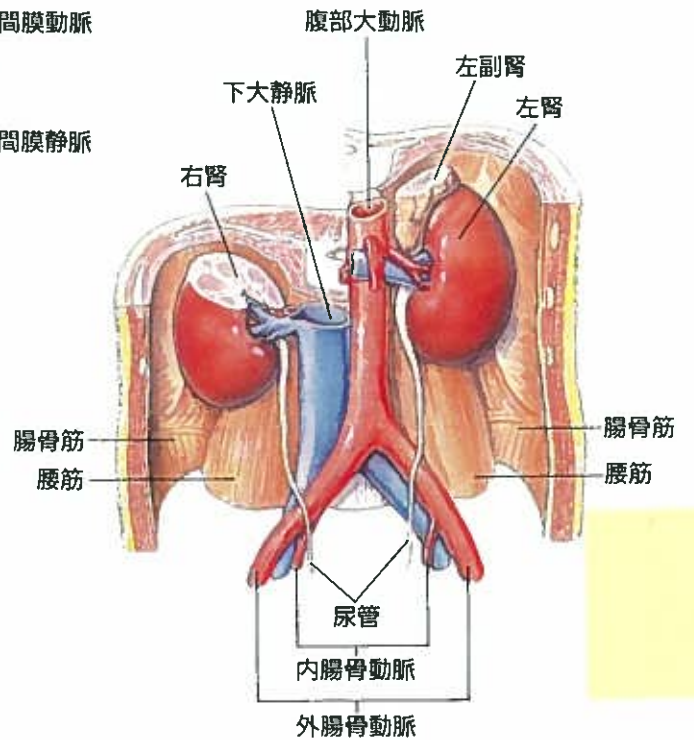

イラストでみる骨盤腔の解剖

